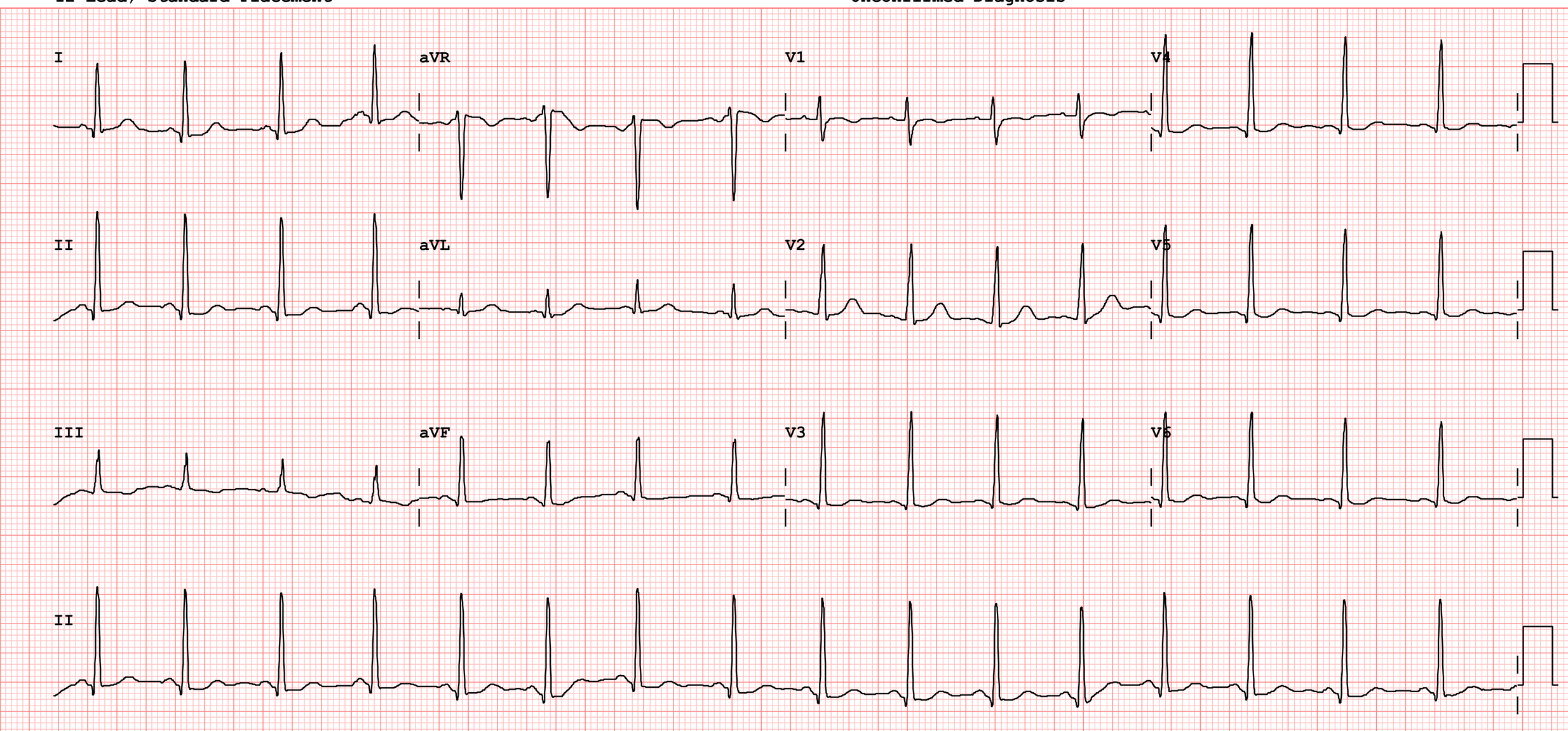
DUPAM SANDEEPTHI 27/12/2021 15:16:15

34 Years Female SRINIVASA HEART CENTRE,HNK,WGL.

Rate	98	. SINUS RHYTHM	normal P axis, V-rate 50- 99
RR	612	. BORDERLINE SHORT PR INTERVAL	PR int <120mS
PR	111	. BORDERLINE T WAVE ABNORMALITIES	T/QRS ratio < 1/20 or flat T
QRSD	79		
QT	329		
QTcB	421		
QTcF	388		
--AXIS--			
P	49		
QRS	51		
T	5		

- BORDERLINE ECG -

12 Lead; Standard Placement Unconfirmed Diagnosis



Device: Speed: 25 mm/sec Limb: 10 mm/mV Chest: 10.0 mm/mV F 60~ 0.15-150 Hz 100B CL P?